

RAPID-CTCA Scan Report Form

To be completed by the reporting radiologist/cardiologist
Please refer to the study guidance document if required

Participant No: <input style="width: 20px; height: 20px;" type="text"/> <input style="width: 20px; height: 20px;" type="text"/> <input style="width: 20px; height: 20px;" type="text"/> <input style="width: 20px; height: 20px;" type="text"/>	CTCA performed? Yes <input type="checkbox"/> No <input type="checkbox"/> If Yes, Date: <input style="width: 20px;" type="text"/> <input style="width: 20px;" type="text"/> / <input style="width: 20px;" type="text"/> <input style="width: 20px;" type="text"/> / <input style="width: 20px;" type="text"/> <input style="width: 20px;" type="text"/> Time: <input style="width: 20px;" type="text"/> : <input style="width: 20px;" type="text"/> : <input style="width: 20px;" type="text"/> <input style="width: 20px;" type="text"/>
If No, reason: <input type="checkbox"/> Patient withdrawal <input type="checkbox"/> Patient deterioration <input type="checkbox"/> Patient non-compliant in scan <input type="checkbox"/> CT scanner not available <input type="checkbox"/> Radiologist not available <input type="checkbox"/> Radiographer not available <input type="checkbox"/> Death <input type="checkbox"/> STEMI <input type="checkbox"/> Atrial Fibrillation <input type="checkbox"/> ICU Admission <input type="checkbox"/> Protocol Deviation <input type="checkbox"/> High CAC score <input type="checkbox"/> Other If other, specify: _____	Inpatient <input type="checkbox"/> Ambulatory <input type="checkbox"/> Prospective (Step and Shoot) <input type="checkbox"/> Retrospective <input type="checkbox"/> Flash <input type="checkbox"/> Type of Scanner Siemens <input type="checkbox"/> Toshiba <input type="checkbox"/> Phillips <input type="checkbox"/> GE <input type="checkbox"/> Other <input type="checkbox"/> If other, specify: _____ Number of Detector 64 <input type="checkbox"/> 80 <input type="checkbox"/> 96 <input type="checkbox"/> 128 <input type="checkbox"/> 256 <input type="checkbox"/> 320 <input type="checkbox"/> DLP <input style="width: 20px;" type="text"/> <input style="width: 20px;" type="text"/> <input style="width: 20px;" type="text"/> <input style="width: 20px;" type="text"/> mGy-cm Tot contrast Vol <input style="width: 20px;" type="text"/> <input style="width: 20px;" type="text"/> ml Heart Rhythm (Pre-scan): Sinus <input type="checkbox"/> AF <input type="checkbox"/> Ectopic <input type="checkbox"/> Heart rate (Pre-scan): <input style="width: 20px;" type="text"/> bpm Heart Rhythm (during scan): Sinus <input type="checkbox"/> AF <input type="checkbox"/> Ectopic <input type="checkbox"/> Heart rate (during scan): <input style="width: 20px;" type="text"/> bpm Beta Blocker Administered? Yes <input type="checkbox"/> No <input type="checkbox"/> GTN Administered? Yes <input type="checkbox"/> No <input type="checkbox"/> Total CAC Score completed? Yes <input type="checkbox"/> No <input type="checkbox"/> If Yes, Total Score <input style="width: 20px;" type="text"/> <input style="width: 20px;" type="text"/> AU
Scan quality: <input type="checkbox"/> Good (diagnostic) <input type="checkbox"/> Moderate (diagnostic but sub-optimal) <input type="checkbox"/> Poor (limited diagnostic) <input type="checkbox"/> Non-diagnostic (uninterpretable) <input type="checkbox"/> Indeterminate	

Diameter Stenosis	<10%	10-49%	50-69%	≥70%	Subtotal/ total occlusion (100%)	Uninter- pretable	Absent	Stent
1. Proximal RCA	<input type="checkbox"/>	<input type="checkbox"/>	<input type="checkbox"/>	<input type="checkbox"/>	<input type="checkbox"/>	<input type="checkbox"/>	<input type="checkbox"/>	Yes <input type="checkbox"/> No <input type="checkbox"/>
2. Mid RCA	<input type="checkbox"/>	<input type="checkbox"/>	<input type="checkbox"/>	<input type="checkbox"/>	<input type="checkbox"/>	<input type="checkbox"/>	<input type="checkbox"/>	Yes <input type="checkbox"/> No <input type="checkbox"/>
3. Distal RCA	<input type="checkbox"/>	<input type="checkbox"/>	<input type="checkbox"/>	<input type="checkbox"/>	<input type="checkbox"/>	<input type="checkbox"/>	<input type="checkbox"/>	Yes <input type="checkbox"/> No <input type="checkbox"/>
4. RCA/Cx-PDA	<input type="checkbox"/>	<input type="checkbox"/>	<input type="checkbox"/>	<input type="checkbox"/>	<input type="checkbox"/>	<input type="checkbox"/>	<input type="checkbox"/>	Yes <input type="checkbox"/> No <input type="checkbox"/>
5. Left Main Stem	<input type="checkbox"/>	<input type="checkbox"/>	<input type="checkbox"/>	<input type="checkbox"/>	<input type="checkbox"/>	<input type="checkbox"/>	<input type="checkbox"/>	Yes <input type="checkbox"/> No <input type="checkbox"/>
6. Proximal LAD	<input type="checkbox"/>	<input type="checkbox"/>	<input type="checkbox"/>	<input type="checkbox"/>	<input type="checkbox"/>	<input type="checkbox"/>	<input type="checkbox"/>	Yes <input type="checkbox"/> No <input type="checkbox"/>
7. Mid LAD	<input type="checkbox"/>	<input type="checkbox"/>	<input type="checkbox"/>	<input type="checkbox"/>	<input type="checkbox"/>	<input type="checkbox"/>	<input type="checkbox"/>	Yes <input type="checkbox"/> No <input type="checkbox"/>
8. Distal LAD	<input type="checkbox"/>	<input type="checkbox"/>	<input type="checkbox"/>	<input type="checkbox"/>	<input type="checkbox"/>	<input type="checkbox"/>	<input type="checkbox"/>	Yes <input type="checkbox"/> No <input type="checkbox"/>
9. LAD first diagonal	<input type="checkbox"/>	<input type="checkbox"/>	<input type="checkbox"/>	<input type="checkbox"/>	<input type="checkbox"/>	<input type="checkbox"/>	<input type="checkbox"/>	Yes <input type="checkbox"/> No <input type="checkbox"/>
10. LAD second diagonal	<input type="checkbox"/>	<input type="checkbox"/>	<input type="checkbox"/>	<input type="checkbox"/>	<input type="checkbox"/>	<input type="checkbox"/>	<input type="checkbox"/>	Yes <input type="checkbox"/> No <input type="checkbox"/>
11. Proximal circumflex	<input type="checkbox"/>	<input type="checkbox"/>	<input type="checkbox"/>	<input type="checkbox"/>	<input type="checkbox"/>	<input type="checkbox"/>	<input type="checkbox"/>	Yes <input type="checkbox"/> No <input type="checkbox"/>
12. First obtuse marginal/intermediate	<input type="checkbox"/>	<input type="checkbox"/>	<input type="checkbox"/>	<input type="checkbox"/>	<input type="checkbox"/>	<input type="checkbox"/>	<input type="checkbox"/>	Yes <input type="checkbox"/> No <input type="checkbox"/>
13. AV circumflex	<input type="checkbox"/>	<input type="checkbox"/>	<input type="checkbox"/>	<input type="checkbox"/>	<input type="checkbox"/>	<input type="checkbox"/>	<input type="checkbox"/>	Yes <input type="checkbox"/> No <input type="checkbox"/>
14. Second obtuse marginal	<input type="checkbox"/>	<input type="checkbox"/>	<input type="checkbox"/>	<input type="checkbox"/>	<input type="checkbox"/>	<input type="checkbox"/>	<input type="checkbox"/>	Yes <input type="checkbox"/> No <input type="checkbox"/>
15. Mid/distal circumflex	<input type="checkbox"/>	<input type="checkbox"/>	<input type="checkbox"/>	<input type="checkbox"/>	<input type="checkbox"/>	<input type="checkbox"/>	<input type="checkbox"/>	Yes <input type="checkbox"/> No <input type="checkbox"/>



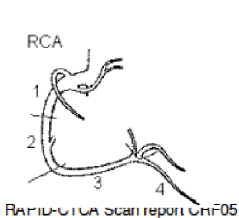

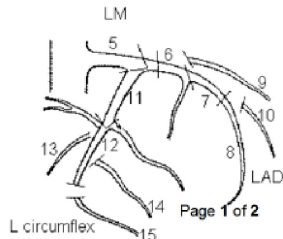

Place hospital label here:

Other cardiac findings Yes No

Tick **all** that apply:

- Aortic valve calcification
- Mitral valve calcification
- Cardiomegaly (select all applicable)
(LV LA RA RV LV wall thinning
(regional global Hypertrophic obstructive cardiomyopathy
- Left ventricular hypertrophy
- Pericardial disease
- Pulmonary hypertension
- Significant other (specify): _____

Non-cardiac findings Yes No

Tick **all** that apply:

- Significant lymphadenopathy
- Mediastinal masses
- Pneumonia
- Pulmonary emboli
- Pulmonary mass or nodule
- Pulmonary Hypertension
- Parenchymal lung disease
(emphysema pulmonary fibrosis Other Pleural disease
(No plaques thickening pleural effusions (specify) _____
- Hiatus hernia
- Liver pathology
- AAA
- Thoracic/Aortic dissection
- Bone pathology (If yes, specify) _____
- Significant other (specify) _____

Treatment History CABG? Yes No

Graft	<10%	10-49%	50-69%	≥70%	Subtotal/ total occlusion (100%)	Uninter- pretable	Absent	Stent
1. LIMA	<input type="checkbox"/>	<input type="checkbox"/>	<input type="checkbox"/>	<input type="checkbox"/>	<input type="checkbox"/>	<input type="checkbox"/>	<input type="checkbox"/>	Yes <input type="checkbox"/> No <input type="checkbox"/>
2. RIMA	<input type="checkbox"/>	<input type="checkbox"/>	<input type="checkbox"/>	<input type="checkbox"/>	<input type="checkbox"/>	<input type="checkbox"/>	<input type="checkbox"/>	Yes <input type="checkbox"/> No <input type="checkbox"/>
3. Other arterial graft	<input type="checkbox"/>	<input type="checkbox"/>	<input type="checkbox"/>	<input type="checkbox"/>	<input type="checkbox"/>	<input type="checkbox"/>	<input type="checkbox"/>	Yes <input type="checkbox"/> No <input type="checkbox"/>
4. SVG 1	<input type="checkbox"/>	<input type="checkbox"/>	<input type="checkbox"/>	<input type="checkbox"/>	<input type="checkbox"/>	<input type="checkbox"/>	<input type="checkbox"/>	Yes <input type="checkbox"/> No <input type="checkbox"/>
5. SVG 2	<input type="checkbox"/>	<input type="checkbox"/>	<input type="checkbox"/>	<input type="checkbox"/>	<input type="checkbox"/>	<input type="checkbox"/>	<input type="checkbox"/>	Yes <input type="checkbox"/> No <input type="checkbox"/>
6. SVG 3	<input type="checkbox"/>	<input type="checkbox"/>	<input type="checkbox"/>	<input type="checkbox"/>	<input type="checkbox"/>	<input type="checkbox"/>	<input type="checkbox"/>	Yes <input type="checkbox"/> No <input type="checkbox"/>

CTCA Interpretation

Coronary Artery Disease: Yes No

If Yes:

Obstructive

(diameter stenosis >70% of > 1 major epicardial vessel or > 50% of left main stem)

Non-obstructive

(diameter stenosis <70% but >10% and/or calcium score > 400 AU and/or >90% for age and sex)

CAD findings identified on CTCA as cause of chest pain (select one)

Definite Possible Unlikely No

Non-CAD finding that requires clinical intervention (select one)

Definite Possible Unlikely No

Comments:

1st Reviewer

Print Name _____

Date of report _____

Time _____

Signature _____

Role (tick one): Cardiologist Radiologist

2nd Reviewer

(If applicable)

Print Name _____

Date of report _____

Time _____

Signature _____

Role (tick one): Cardiologist Radiologist